

# The Open Access Israeli Journal of Aquaculture – Bamidgeh

As from **January 2010** The Israeli Journal of Aquaculture - Bamidgeh (IJA) will be published exclusively as **an on-line Open Access (OA)** quarterly accessible by all AquacultureHub (<http://www.aquaculturehub.org>) members and registered individuals and institutions. Please visit our website (<http://siamb.org.il>) for free registration form, further information and instructions.

This transformation from a subscription printed version to an on-line OA journal, aims at supporting the concept that scientific peer-reviewed publications should be made available to all, including those with limited resources. The OA IJA does not enforce author or subscription fees and will endeavor to obtain alternative sources of income to support this policy for as long as possible.

## Editor-in-Chief

Dan Mires

## Editorial Board

|                         |   |
|-------------------------|---|
| <b>Sheenan Harpaz</b>   | Agricultural Research Organization<br>Beit Dagan, Israel                      |
| <b>Zvi Yaron</b>        | Dept. of Zoology<br>Tel Aviv University<br>Tel Aviv, Israel                   |
| <b>Angelo Colorni</b>   | National Center for Mariculture, IOLR<br>Eilat, Israel                        |
| <b>Rina Chakrabarti</b> | Aqua Research Lab<br>Dept. of Zoology<br>University of Delhi                  |
| <b>Ingrid Lupatsch</b>  | Swansea University<br>Singleton Park, Swansea, UK                             |
| <b>Jaap van Rijn</b>    | The Hebrew University<br>Faculty of Agriculture<br>Israel                     |
| <b>Spencer Malecha</b>  | Dept. of Human Nutrition, Food<br>and Animal Sciences<br>University of Hawaii |
| <b>Daniel Golani</b>    | The Hebrew University of Jerusalem<br>Jerusalem, Israel                       |
| <b>Emilio Tibaldi</b>   | Udine University<br>Udine, Italy  |

## Copy Editor

Ellen Rosenberg

Published under auspices of  
**The Society of Israeli Aquaculture and  
Marine Biotechnology (SIAMB),  
University of Hawaii at Manoa Library**

and  
**University of Hawaii Aquaculture  
Program** in association with  
**AquacultureHub**

<http://www.aquaculturehub.org>



UNIVERSITY  
of HAWAII  
MĀNOA  
LIBRARY



**AquacultureHub**  
educate • learn • share • engage

ISSN 0792 - 156X

© Israeli Journal of Aquaculture - BAMIGDEH.

PUBLISHER:

Israeli Journal of Aquaculture - BAMIGDEH -  
Kibbutz Ein Hamifratz, Mobile Post 25210,  
ISRAEL

Phone: + 972 52 3965809

<http://siamb.org.il>

## SHORT COMMUNICATION

**ENTERIC RED MOUTH DISEASE IN CULTURED  
RAINBOW TROUT (*ONCORHYNCHUS MYKISS*)  
ON THE BLACK SEA COAST OF TURKEY****Süheyla Karatas\*, Akin Candan and Didem Demircan***Department of Fish Diseases, Faculty of Fisheries, Istanbul University, 200 Ordu Caddesi,  
34470 Laleli, Istanbul, Turkey*

(Received 25.12.03, Accepted 26.12.03)

Key words: Black Sea, enteric red mouth, *Oncorhynchus mykiss*, *Yersinia ruckeri***Abstract**

Although *Yersinia ruckeri*, the etiological agent of the enteric red mouth disease (ERM), has been isolated from freshwater fish in several countries, there are few reports of its presence in cultured sea and brackish water fish. The aim of this study was to isolate and identify the etiological agent of disease outbreaks that occurred in rainbow trout cage farms on the Black Sea coast of Turkey in 2002. Clinical observation, biochemical, API 20 NE, and agglutination tests allowed the diagnosis of ERM caused by *Y. ruckeri*, which was successfully treated with medicated feed (oxytetracycline at 75 mg per kg body weight per day for 10 days).

**Introduction**

The genus *Yersinia*, of the Enterobacteriaceae family consists of Gram negative short rods. *Yersinia ruckeri* is an important primary pathogen of fish and the causative agent of enteric red mouth disease that primarily affects rainbow trout and other salmonids. Yersiniosis or enteric red mouth (ERM) is a serious infectious disease in the rainbow trout farming industry and causes economic problems in

many countries. *Y. ruckeri* was reported in Atlantic salmon in Norway and Scotland, burbot in Canada, sturgeon in France, whitefish and Atlantic salmon in Finland, and rainbow trout in Greece, Turkey, Iran and Venezuela (Ross et al., 1966; Frerichs et al., 1985; Giorgetti et al., 1985; Bragg and Henton, 1986; Rintamaki et al., 1986; Sparboe et al., 1986; Dwilow et al., 1987; Vuillaume et al., 1987; Dear, 1988;

---

\* Corresponding author. Fax: +90-212-5140379, e-mail: skaratas@istanbul.edu.tr

Bullock and Cipriano, 1990; Savvidis, 1990; Timur and Timur, 1991; Alvarez et al., 1992; McCormic and McLoughlin, 1993; Petrie et al., 1996; Soltani et al., 1999). Although known to be a pathogen of freshwater fish, it was isolated from marine fish as well (Sparboe et al., 1986).

The disease was first reported in cultured rainbow trout in Turkey by Timur and Timur (1991) and later in cultured rainbow trout in freshwater (Cagırgan and Yürekliürk, 1991; Karatas and Candan, 1997; Savaser and Diler, 1997).

The mode of transmission of ERM has been related to wild or farmed carrier fish and other putative vectors such as aquatic invertebrate and birds (Willumsen, 1989). The pathogen has been isolated from the feces of carrier fish even two months after an ERM outbreak (Rodgers, 1992). The survival of *Y. ruckeri* was examined by Romalde et al. (1994) who concluded that salinity may effect survival time of *Y. ruckeri* and that the strain can survive in 15‰ salinity for three months. Diler and Ekici (2003) found that the optimal growth for *Y. ruckeri* strains occurs at 5‰ and 15‰ salinity. Salinity of 9‰ did not prevent ERM, but mortality of rainbow trout was significantly reduced with each increase in salinity (Altınok and Grizzle, 2001).

For many years, the inland Black Sea has contributed about 70% of the total fish production of Turkey. Because of its low salinity (16‰) and appropriate water temperature, both fresh and marine fish are cultured in these waters. The Black Sea coast has appropriate salinity and temperature conditions for rainbow trout farming in net cages (Okumus et al., 1997; Sener, 2002). Rainbow trout production in net cages in the Black Sea is around 1700 tons yearly (Memis, 2003). The aim of this study was to isolate and identify the etiological agent of disease outbreaks among rainbow trout cage farms on the Black Sea coast of Turkey.

#### Materials and Methods

During May, 2002, unusual mortality outbreaks occurred among rainbow trout cage farms in Ordu Peninsula on the Black Sea

coast of Turkey to which cultured rainbow trout were transferred during November 2001 at approximately 70-80 g.

During the outbreak, the seawater temperature was 16°C and the fish averaged 250 g. Cumulative mortality reached approximately 3%. Diseased fish were transported to the Fish Diseases Laboratory and examined to diagnose the responsible agent. Samples from the kidney, liver, and spleen were inoculated on tryptic soy agar (TSA, Merck). The agar plates were incubated at 20°C for 48 h. After purifying the cultures, biochemical and physiological tests were carried out on the isolates according to standard tube methods. Colonies were diluted in sterile pure water and API 20NE strips were inoculated according to the manufacturer's instructions at an incubation temperature of 20°C for 48 h. The isolated bacteria were characterized using the API 20NE system and the identity was confirmed using a Bionor Mono Yr kit (BioNor Mono AS, BIONOR Aqua, Skien, Norway). Then the isolated bacteria were inoculated into Shotts-Waltman medium.

Susceptibility of the isolated strains to various antibiotics and a test for sensitivity against O/129 Vibriostat 150 µg were determined by the disc diffusion method on Mueller-Hinton agar (MHA) using commercially available discs.

Samples were taken from the skin, muscle, gills, heart, intestine, liver, kidney, and spleen, and fixed in 10% formaldehyde for histopathological examination. Sections were stained with hematoxylin and eosin (Roberts, 1978).

#### Results and Discussions

Exophthalmus, hemorrhages at the base of the ventral fin and mouth, swelling in the abdominal region, prolapsus, and hemorrhages in the anus were observed on post-mortem examination of fish. The internal pathology involved hemorrhages in the muscle and swim bladder, and enlarged bright red spleen, kidney, and liver. The stomach and intestine were full of fluid. These results agree with earlier findings described by Bragg and Henton (1986), Sparboe et al. (1986), Vuillaume et al. (1987), Bruno (1990),

Savvidis (1990), Timur and Timur (1991), Alvarez et al. (1992), Inglis et al. (1993), and Petrie et al. (1996). Parasitological examination was negative.

Cream-colored, smooth, round colonies were isolated from the liver and kidney of four examined fish. Gram negative, motile, cytochrome oxidase-negative, fermentative, rod-shaped bacterial strains were identified in the isolated colonies. Green colonies with surrounding opaque haloes due to a zone of hydrolysis appeared on Shotts-Waltman medium. The biochemical, morphological, and physiological characteristics and API 20NE results of the isolates are shown in Table 1. The isolates tested positive in the agglutination tests for *Y. ruckeri*. Clinical observation, biochemical and API 20 NE test results, and the agglutination test led to the diagnosis of enteric red mouth disease (ERM) caused by *Y. ruckeri*. The result of the biochemical tests agree with Stevenson and Daly (1982), De La Cruz et al. (1986), Vuillaume et al. (1987), Savvidis (1990), Timur and Timur (1991), Inglis et al. (1993), McCormick and McLoughlin (1993), Savaser and Diler (1997), Soltani et al. (1999), and Oraic et al. (2002).

Histologically, there were several necrotic areas and a loss of hemapoietic tissue in the anterior and posterior parts of the kidney (Fig. 1). The liver was also necrotic and diffused vacuolation of hepatocytes were prominent (Fig. 2). Within the digestive tract, especially the intestine, necrosis of the mucosa and sloughing into the lumen occurred (Fig. 3). Our histological results were similar with the findings of Wobeser (1973), Bruno (1990), Timur and Timur (1991), Petrie et al. (1996), and Horne and Barnes (1999).

All strains were sensitive to trimethoprim (5 µg), flumequine (30 µg), and oxytetracycline (30 µg), and resistant to oxolinic acid (2 µg). The disease outbreak was treated with medicated feed (oxytetracycline, 75 mg/kg body weight/day for 10 days). Bacterial susceptibility to antimicrobial agents was similar to Giorgetti et al. (1985), Sparboe et al. (1986), Savvidis (1990), and Karatas and Candan (1997). In contrast, Dear's isolates were sensitive to oxolinic acid (Dear, 1988).

Table 1. Biochemical, morphological characteristics, and API 20NE results of *Yersinia ruckeri* isolated from the liver and kidney of rainbow trout cultured on the Black Sea coast of Turkey.

| Characteristic              | Liver, kidney |
|-----------------------------|---------------|
| Gram                        | –             |
| Motility                    | +             |
| TSI                         | +             |
| Cytochrome oxidase          | –             |
| O/F test                    | F             |
| Nitrate                     | +             |
| Tryptophane                 | –             |
| Urea                        | +             |
| Esculine                    | –             |
| Gelatin                     | +             |
| Arabinose                   | –             |
| Mannose                     | +             |
| Gluconate                   | –             |
| Caprate                     | +             |
| Adipate                     | –             |
| Citrate                     | +             |
| Acid from glucose           | +             |
| Gas from glucose            | –             |
| Sucrose                     | –             |
| Fructose                    | +             |
| Mannitol                    | +             |
| Hydrolysis of ornithine     | +             |
| Hydrolysis of lysine        | +             |
| Hydrolysis of arginine      | –             |
| H <sub>2</sub> S production | –             |
| Indole                      | –             |
| Metil red                   | –             |
| Sorbitol                    | –             |
| Starch                      | –             |
| Hydrolysis of gelatin       | +             |
| Methyl red                  | +             |
| Voges Proskauer             | –             |
| Oxytetracycline             | S             |
| Flumequine                  | S             |
| Oxolinic acid               | R             |
| Sulphonamides               | R             |
| Trimethoprim                | S             |
| Catalase                    | +             |
| Growth on Shotts-Waltman    | +             |

+ Positive reaction; – Negative reaction; F Fermentative, S Sensitive; R Resistant..

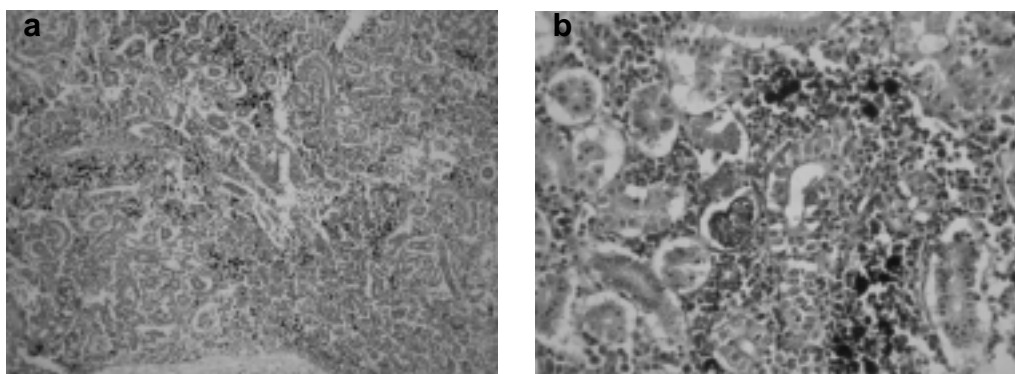

Fig. 1. Posterior kidney of diseased fish shows reduction of hemopoietic tissue and necrosis of the renal tubules: (a) hematoxylin and eosin stain x 10, (b) hematoxylin and eosin stain x 40.

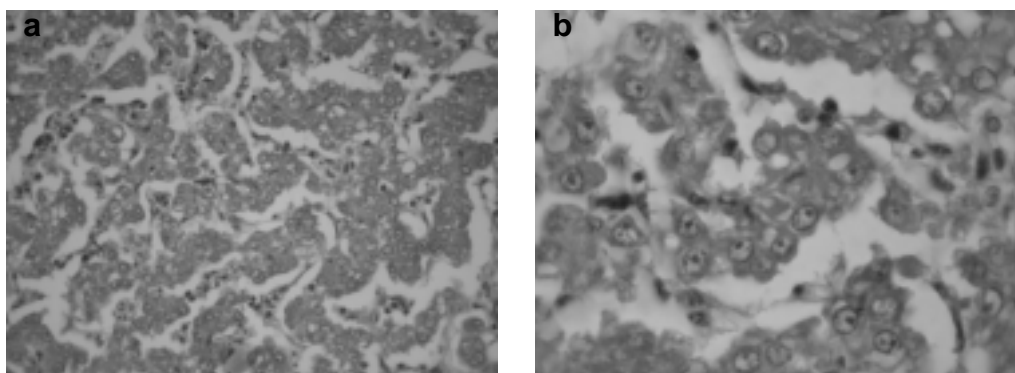

Fig. 2. Severe necrotic areas and extensive vacuolation of cytoplasm of hepatocytes: (a) hematoxylin and eosin stain x 10, (b) hematoxylin and eosin stain x 40.

This first report of the outbreak of enteric red mouth disease in rainbow trout raised in the Black Sea indicates that the long term survival of this bacterium in the salinity of the Black Sea enables it to cause outbreaks, confirming earlier reports that the salinity tolerance of *Y. ruckeri* causes mortality in rainbow trout (Thorsen et al., 1992; Altınok and Grizzle, 2001). It remains for future investigations to determine the source of the infection.

#### References

- Altınok I. and J.M. Grizzle**, 2001. Effects of salinity on *Yersinia ruckeri* infection of rainbow trout and brown trout. *J. Aquatic Animal Health*, 13:334-339.
- Alvarez J.D., Austin B. and D.A. Conroy**, 1992. First outbreak of enteric red mouth in rainbow trout (*Oncorhynchus mykiss*, Walbaum) cultured in Venezuela. *Bull. Eur. Assoc. Fish Pathologists*, 12(3):83.

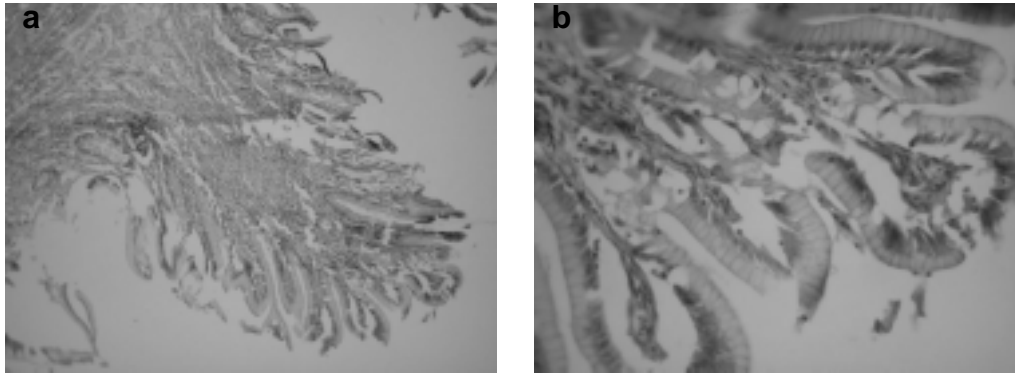

Fig. 3. Necrosis of the intestinal mucosa and sloughing into the lumen: (a) hematoxylin and eosin stain x 10, (b) hematoxylin and eosin stain x 40.

- Bragg R.R. and M.M. Henton**, 1986. Isolation of *Yersinia ruckeri* from rainbow trout in South Africa. *Bull. Eur. Assoc. Fish Pathologists*, 6(1):5.
- Bruno D.W.** 1990. Enteric red mouth disease. *Aquacult. Information Ser.*, 10:1-5.
- Bullock G.L. and R.C. Cipriano**, 1990. Enteric red mouth disease of salmonids. pp. 1-5. In: *Fish Disease Leaflet 82*. United States Department of the Interior, Fish and Wildlife Service.
- Çagırgan H. and O. Yüreklitürk**, 1991. First isolation of *Yersinia ruckeri* from rainbow trout farm in Turkey. p. 131. In: *5th Conf. EAAP, Disease of Fish and Shellfish - Book of Abstracts*. August 24-29, Hungary.
- Dear G.** 1988. *Yersinia ruckeri* isolated from Atlantic salmon in Scotland. *Bull. Eur. Assoc. Fish Pathologists*, 8(2):18.
- De La Cruz J.A., Rodriguez A., Tejedor C., De Lucas E. and L.R. Orozco**, 1986. Isolation and identification of *Yersinia ruckeri*, causal agent of enteric red mouth disease (ERM), for the first time in Spain. *Bull. Eur. Assoc. Fish Pathologists*, 6(2):43-44.
- Diler O. and S. Ekici**, 2003. The effect of variations in salinity and pH on the *in vitro* growth rate of *Yersinia ruckeri* strains. *S.D.Ü. Egirdir Su Ürünleri Fakültesi Dergisi*, 9:63-70.
- Dwiliw A.G., Souter B.W. and K. Knight**, 1987. Isolation of *Yersinia ruckeri* from burbot, *Lota lota* (L.), from the Mackenzie River, Canada. *J. Fish Dis.*, 10:315-317.
- Frerichs G.N., Stewart A. and R.O. Collins**, 1985. Atypical infection of rainbow trout, *Salmo gairdneri* Richardson, with *Yersinia ruckeri*. *J. Fish Dis.*, 8:383-387.
- Giorgetti G., Ceschia G. and G. Bovo**, 1985. First isolation of *Yersinia ruckeri* in farmed rainbow trout in Italy. pp. 161-166. In: A.E. Ellis (ed.). *Fish and Shellfish Pathology*. Academic Press, London.
- Horne M.T. and A.C. Barnes**, 1999. Enteric red mouth disease. pp. 455-477. In: P.T.K. Woo, D.W. Bruno (eds.). *Fish Diseases and Disorders*, vol. 3. CABI Publ., New York.
- Inglis V., Roberts R.J. and N.R. Bromage**, 1993. *Bacterial Diseases of Fish*, Blackwell Sci. Publ., London. 312 pp.
- Karatas Dügenci S. and A. Candan**, 1997. Marmara bölgesindeki bir gökkusagı alabalığı (*O. mykiss*) işletmesinde yersiniozis vakası. *IX. Ulusal Su Ürünleri Sempozyumu*, Eylül 17-19, Egirdir, Isparta.
- McCormic J.I. and M.F. McLoughlin**, 1993. The characterization and pathogenicity of the first isolate of *Yersinia ruckeri* from rainbow trout (*Oncorhynchus mykiss* Walbaum) in Northern Ireland. *Bull. Eur. Assoc. Fish Pathologists*, 13(4):138.

- Memis D.**, 2003. Review of marine aquaculture development in Turkey. *World Aquacult.*, 34:4.
- Okumus I., Küçük E., Başçınar N., Sahin T. and B. Akbulut**, 1997. Deniz levregi (*Dicentrarchus labrax*) yavrularının dogu karadeniz de büyüme performansı. *Akdeniz Balıkçılık Kongresi*, Nisan 9-11. E.Ü. Su Ürünleri Fakültesi, İzmir.
- Oraic D., Zrncic S., Sostaric B., Bazulic D. and Z. Lipej**, 2002. Occurrence of enteric red mouth disease in rainbow trout (*Oncorhynchus mykiss*) on farms in Croatia. *Acta Veterinaria Hungarica*, 50(3):283-291.
- Petrie J., Bruno D.W. and T.S. Hastings**, 1996. Isolation of *Yersinia ruckeri* from wild, Atlantic salmon, *Salmo salar* L., in Scotland. *Bull. Eur. Assoc. Fish Pathologists*, 16(3):83.
- Rintamaki P., Tellervo Valtonen E. and G.N. Frerichs**, 1986. Occurrence of *Yersinia ruckeri* infection in farmed whitefish, *Coregonus peled* Gmelin and *Coregonus muksun* Pallas, and Atlantic salmon, *Salmo salar* L., in northern Finland. *J. Fish Dis.*, 9:137-140.
- Roberts R.**, 1978. *Fish Pathology*. Bailliere Tindall, London. 317 pp.
- Rodgers C.J.**, 1992. Development of a selective-differential medium for the isolation of *Yersinia ruckeri* and its application in epidemiological studies. *J. Fish Dis.*, 15:243-254.
- Romalde J.L., Barja J.L., Magarinos B. and A.E. Toranzo**, 1994. Starvation survival processes of the bacterial fish pathogen, *Yersinia ruckeri*. *Syst. Appl. Microbiol.*, 17:161-168.
- Ross A.J., Rucker R.R. and W.H. Ewing**, 1966. Description of a bacterium associated with red mouth disease of rainbow trout (*Salmo gairdneri*). *Canadian J. Microbiol.*, 12:763-770.
- Savaser S. and O Diler**, 1997. An investigation on the morphological and biochemical properties of the *Yersinia ruckeri* causing of enteric red mouth. *Mediterranean Fish. Congress - Abstracts*. April 9-11, İzmir.
- Savvidis G.K.**, 1990. First isolation of *Yersinia ruckeri* from rainbow trout, *Oncorhynchus mykiss*, in Greece. *Bull. Eur. Assoc. Fish Pathologists*, 10(5):131.
- Sener E.**, 2002. Farming of the rainbow trout, *Oncorhynchus mykiss*, in the Black Sea region of Turkey. *Turkish J. Fish. Aquatic Sci.*, 2:93-96.
- Soltani M., Fadaei Fard F. and M.R. Mehrabi**, 1999. First report of a yersiniosis-like infection in Iranian farmed rainbow trout. *Bull. Eur. Assoc. Fish Pathologists*, 19(4):173.
- Sparboe O., Koren C., Hastein T., Poppe T. and H. Stenwig**, 1986. The first isolation of *Yersinia ruckeri* from farmed Norwegian salmon. *Bull. Eur. Assoc. Fish Pathologists*, 6(2):41.
- Stevenson R.M.W. and J.G. Daly**, 1982. Biochemical and serological characteristics of Ontario isolates of *Yersinia ruckeri*. *Canadian J. Fish. Aquatic Sci.*, 39:870-876.
- Thorsen B.K., Enger O., Norland S. and K.A. Hoff**, 1992. Long-term starvation survival of *Yersinia ruckeri* at different salinities studied by microscopical and flowcytometric methods. *Appl. Environ. Microbiol.*, 58(5):1624-1628.
- Timur G. and M. Timur**, 1991. An outbreak of enteric red mouth disease in farmed rainbow trout (*O. mykiss*) in Turkey. *Bull. Eur. Assoc. Fish Pathologists*, 11(5):182.
- Vuillaume A., Brun R., Chene P., Sochon E. and R. Lesel**, 1987. First isolation of *Yersinia ruckeri* from sturgeon, *Acipenser baeri* Brandt, in south west. *Bull. Eur. Assoc. Fish Pathologists* 7(1):18.
- Willumsen B.**, 1989. Birds and wild fish potential vectors of *Yersinia ruckeri*. *J. Fish Dis.*, 12: 275-277.
- Wobeser G.**, 1973. An outbreak of red mouth disease in rainbow trout (*Salmo gairdneri*) in Saskatchewan. *J. Fish. Res. Board Canada*, 30(4):571-575.