Two cases of *Klebsiella pneumoniae* primary liver abscesses; an emerging clinical entity among diabetics

Penelope J. Harris MD, Jeffrey T. Laczek MD, Roger D. Polish MD, and Susan L. Fraser MD

Editor's Note:

This paper was presented at the last Annual Scientific Session of the American College of Physicians Hawaii Chapter.

Abstract

Klebsiella pneumoniae liver abscesses with limited antibiotic resistance have been increasing among diabetics in various geographic regions, most notably in Taiwan. Two cases of Hawaiian diabetic men with Klebsiella pneumoniae primary liver abscesses are presented as well as a brief review of the literature.

Introduction

Pyogenic liver abscesses are common among visceral abscesses and may arise from local spread of intraperitoneal infections or via hematogenous seeding. They are often composed of mixed facultative and anaerobic species, though single organism or amoebic isolates are possible. Clinical manifestations are often nonspecific and may include fever, chills, weight loss, anorexia. nausea or vomiting, right upper quadrant tenderness, hepatomegaly or jaundice. Alkaline phosphatase is frequently elevated, though elevated aminotransferases, hyperbilirubinemia, leukocytosis and anemia or right-sided pleural effusions may be seen. Diagnosis is made radiographically with ultrasound or computed tomography. Treatment consists of diagnostic and therapeutic drainage, as well as appropriate prolonged antibiotic therapy. Presented below are two cases of diabetic men with primary liver abscesses.

Authors' Affiliation
- Department of Internal
Medicine, Tripler Army Medical
Center, Honolulu, HI 96859
(P.J.H., J.T.L., R.D.P., S.L.F.)

The opinions expressed are those of the authors and should

not be construed as official or

as representing those of US

Department of Defense.

article submission.

Department of the Army or of the

No support in the form of grants.

equipment or drugs, or any other source, has been provided to

any of the authors regarding this

Correspondence to: Penelope J. Harris MD c/o Jeffrey T. Laczek MD Department of Internal Medicine 1 Jarrett White Road Honolulu, HI, 96859 Ph: (808) 433-4049

Fax: (808) 433-1555 Email: harrispenelope@yahoo.com

Case 1

A 49 year old Hawaiian diabetic man presented to the emergency department with myalgias and shortness of breath. He was diagnosed with atypical community-acquired pneumonia (normal chest radiograph), and returned four days later for persistent symptoms as well as nausea, vomiting, fever and right upper quadrant pain. Pertinent labs revealed an elevated alkaline phosphatase of 201 (normal <126) units/L, an elevated bilirubin of 5.0 mg/dL and a leukocytosis of 14,000/µL. A computed tomograph of the abdomen revealed an

eight by six centimeter abscess (see Figure 1) in the right hepatic lobe. He was admitted to the hospital and subsequently developed septic shock and respiratory distress. In the intensive care unit, the abscess was aspirated and drained (revealing ampicillin-resistant *Klebsiella pneumoniae*). Piperacillin/tazobactam was initially begun, then switched to ciprofloxacin and metronidazole with significant radiographic improvement on prolonged oral therapy.

Case 2

A 56 year old Hawaiian insulin-dependent diabetic man presented to a community hospital with fever to 101° Fahrenheit, rigors, nausea, vomiting, diarrhea, hyperglycemia and septic shock. He reported similar symptoms at home one week prior with spontaneous resolution. On presentation, pertinent labs revealed an elevated alkaline phosphatase of 501 units/L, a total bilirubin of 1.6 mg/dL and a leukocytosis of 17,000/ μL. Computed tomography demonstrated a ten by six centimeter bilobed liver abscess (see Figure 2) which was aspirated, revealing ampicillin-resistant Klebsiella pneumoniae. Cefotaxime and vancomycin were begun intravenously and he was transferred to Tripler Army Medical Center one week later after stabilization. At Tripler, the abscess was drained and antibiotics were switched to ceftriaxone and metronidazole. The abscess decreased in size on computed tomography scan and after continued clinical improvement, his antibiotics were switched to amoxicillin/clavulanate. The drain was removed three days after oral therapy began, and due to local inflammation at the drainage site, the drain was replaced. Due to negative culture growth, the drain was again removed four days later and he continued to improve clinically on prolonged oral antibiotics.

Discussion

A Taiwan study¹ (see Table 1) comparing patients with pyogenic liver abscesses found most patients with K. pneumoniae abscesses had diabetes or glucose intolerance compared to polymicrobial liver abscess control subjects. The patients with K. pneumoniae abscesses

also had minimal associated intraabdominal pathology and lower mortality and relapse rates compared to the polymicrobial subjects. This may have been due to higher rates of septic shock or other associated pathology or inadequate drainage or antibiotic therapy in the control subjects. Klebsiella pneumoniae pyogenic abscesses were single or multiple, often with metastatic infection (12%). Klebsiella pneumoniae serotype K1 has a higher rate of developing endophthalmitis, for which ceftriaxone is a drug of choice due to its high concentration in aqueous humor.² All strains of K. pneumoniae were resistant to ampicillin, with variable resistance to ticarcillin/carbenicillin. Klebsiella pneumoniae abscesses may be associated with gas formation (nitrogen, oxygen, carbon dioxide and hydrogen) due to fermentation of glucose.3

Effects of diabetes appear to interfere with neutrophil chemotaxis and phagocytosis, and may affect Kupffer cells similarly. Macrophages of diabetic mice have altered function and morphology related to underlying common inflammatory and degenerative manifestations of diabetes mellitus. Macrophages have altered expression of tumor necrosis factor-α, lipoprotein lipase and nitric oxide as well as inhibition of interleukin-4 induced activation of macrophages. Polymorphonuclear neutrophils demonstrate impaired adherence, chemotaxis, phagocytosis, and bactericidal activity in diabetics. 9

Primary Klebsiella pneumoniae liver abscesses with limited antibiotic resistance have been reported as an emerging clinical entity among diabetics in various parts of the world including China, 10 Grenada, 11 Singapore,12 the US13 and Korea.14 When a liver abscess is diagnosed, appropriate therapy consists of adequate surgical or percutaneous drainage and administration of antibiotics until the abscess has completely resolved. Klebsiella pneumoniae liver abscesses are relatively benign if found early and treated adequately with good clinical response and low rates of mortality and relapse compared to polymicrobial abscesses. Klebsiella pneumoniae abscesses have an increased rate of metastatic infection, and may rupture or precede sepsis, portending a worse prognosis. A high index of suspicion is required to identify these cases in diabetics with Klebsiella pneumoniae bacteremia or fever of unknown origin.

References

- Jen-Hsien W, et al. Primary liver abscess due to Klebsiella pneumoniae in Taiwan. Clinical Infectious Diseases. 1998;26:1434-8.
- Fung CP, et al. A global emerging disease of Klebsiella pneumoniae liver abscess: is serotype K1 an important factor for complicated endophthalmitis? Gut. 2002;50(3):420-4.
- Lee HL, et al. Clinical significance and mechanism of gas formation of pyogenic liver abscesses due to Klebsiella pneumoniae. Journal of Clinical Microbiology. 2004.42(6):2783-5.
- Tan JS, et al. Neutrophil dysfunction in diabetes mellitus. Journal of Laboratory and Clinical Medicine. 1975.85:26-33.

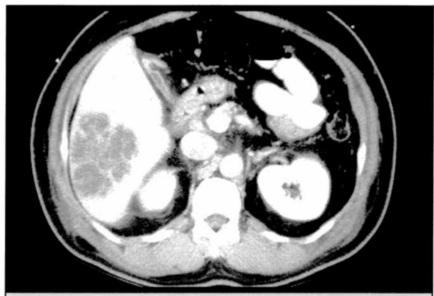

Figure 1.— Eight by six centimeter hepatic abscess.

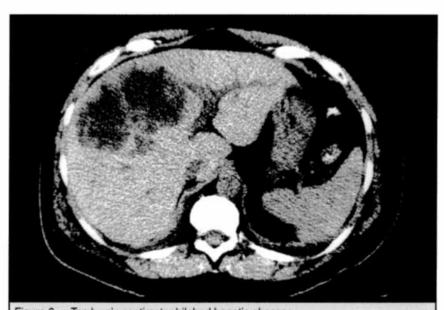

Figure 2.— Ten by six centimeter bilobed hepatic abscess.

Table 1.— Comparison of patients with *K. pneumoniae* or polymicrobial liver abscesses.

Taiwan study ¹ of 182 patients with liver abscesses		
Liver Abscess 1° Bacteria	K. pneumoniae	Polymicrobial
Patient Number	160	22
Diabetes or Glucose Intolerance	75%	<5%
1° Intraabdominal Pathology (e.g. ruptured appendix)	0.6%	95%
Evidence of Metastatic Infection	12%	0%
Relapse Rate	4%	41%
Mortality Rate	11%	41%

References

- 5. Eliashiv A, et al. Depression of cell-mediated immunity in diabetes. Archives of Surgery, 1978,113:1180-3.
- Zykova SN, et al. Altered cytokine and nitric oxide secretion in vitro by macrophages from diabetic type-II like db/db mice. Diabetes. 2000.49(9):1451-1458.
- Sartippour MR, Renier G. Upregulation of macrophage lipoprotein lipase in patients with type 2 diabetes: role of peripheral factors. Diabetes. 2000;49(4):597-602.
- Hartman ME, et al. Insulin receptor substrate-2-dependent interleukin-4 signaling in macrophages is impaired in two models of type 2 diabetes mellitus. Journal of Biology and Chemistry. 2004;279(27):28045-28050.
- 9. Delamaire M, et al. Impaired leucocyte functions in diabetic patients. Diabetic Medicine. 1997,14(1):29-34.
- Chou FF, et al. The comparison of clinical course and results of treatment between gas-forming and non-gas-forming pyogenic liver abscess. Archives of Surgery. 1995;130(4):401-5.
- 11. Cobo MF, et al. Liver abscesses caused by Klebsiella pneumoniae in diabetic patients. Revista Clinica Espanola. 1999,199(8):517-
- Liew KV, et al. Pyogenic liver abscess—a tropical centre's experience in management with review of current literature. Singapore Medical Journal. 2000.41(10):489-92.
- Ayinala SR, et al. Pyogenic liver abscesses due to Klebsiella pneumoniae in a diabetic patient. Journal of the Mississippi State Medical Association. 2001;42(3):67-70.
- Lim SW, et al. Clinical significance of Klebsiella pneumoniae in liver abscess. Korean Journal of Gastroenterology. 2003;42(3):226-31

Cancer Research Center Hotline

References

- Centers for Disease Control and Prevention. Best Practices for Comprehensive Tobacco Control Programs August 1999. Atlanta GA: U.S. Department of Health and Human Services, Centers for Disease Control and Prevention, National Center for Chronic Disease Prevention, and Health Promotion, Office on Smoking and Health. August 1999. Reprinted. with corrections.
- Fiore MC., Bailey WC., Cohen SJ., et al. Treating Tobacco Use and Dependence. Clinical Practice Guideline. Rockville, MD: U.S. Department of Health and Human Services, Public Health Service. June 2000.
- Lee H.A., Aune K., 2004. Hawaii Tobacco Prevention and Control Trust Fund Public Awareness Campaign Baseline Evaluation Report. A report submitted to the Hawaii Community Foundation.
- Partners in Corporate Health (2005). Estimated smoking cessation participation paradigm in a defined population: Tools for smoking cessation. Retrieved May 4, 2005, from http://www.tobaccosolutionsonline.com/programparticipationmodel.html

Authors

I. Hye-ryeon Lee PhD

Assistant Professor
Department of Speech Communication
Cancer Research Center of Hawaii
University of Hawaii at Manoa

II. Hali Robinett MPH

Program Director NCI's Cancer Information Service, Pacific Region Cancer Research Center of Hawaii University of Hawaii

III. Diane Mitschke MSW

Partnership Program Coordinator NCI's Cancer Information Service, Pacific Region Cancer Research Center of Hawaii University of Hawaii

IV. Tonya Lowery St. John MPH

Chronic Disease Epidemiologist Tobacco Prevention and Education Program Hawaii State Department of Health

V. Maria Reyes

Assistant Director Coalition for a Tobacco Free Hawaii

VI. Tina Tamai MPH

Client Services Manager Free & Clear, Inc. Hawaii Tobacco Quitline

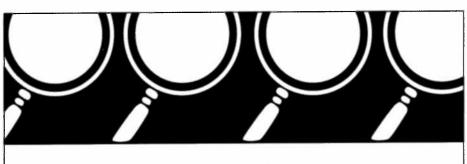

Even the smallest ads are seen in the Hawaii Medical Journal. To place a classified ad call 383-6627.

Classified Notices

To place a classified notice:

HMA members.—As a benefit of membership, HMA members may place a complimentary one-time classified ad in HMJ as space is available.

Nonmembers.—Rates are \$1.50 a word with a minimum of 20 words or \$30. Not commissionable.

For more information call (808) 536-7702.

PART-TIME MD

PARTTIME PHYSICIAN — THE HONOLULU MILITARY ENTRANCE PROCESSING STATION needs a physician to assistin performing medical examinations on applicants for the Armed Forces. M.D. or D.O., any Specialty. Must hold a valid current medical license. NO MALPRACTICE INSURANCE NEEDED. IDEAL FOR A RETIRED PHYSICIAN. CALL John Kustermann M.D. at 471-8725 ext 220.

Space for Lease

WAHIAWA — FINISHED OFFICE /CLINIC SPACE FOR LEASE, ground floor in prestige medical building: 750 sf to 6,000 sf. Central a/c, parking. Suzie: 627-0824.

Kuakini Physicians Tower



For Sale (Leasehold)
Medical Office Condo
Units available from 652 to 1,527 sq. ft.

Prices starting at \$126,500 Design your ideal office space

Lease a finished office space Lease Rents from \$2.40 psf + utilities and parking

Craig Nakamura (PB)

Commercial Properties Of Honolulu 591-8755

Peter M. Lee (R)

Marcus & Associates, Inc. 839-7446